



**Pierre
ATHIAS**

Never Stop Learning

Insuffisance Cardiaque

3. Explorations & Diagnostic de l'Insuffisance cardiaque



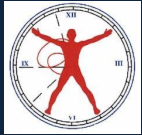

**Pierre
ATHIAS**

Never Stop Learning

Echographie hypertrophie Cardiaque

figure 1 : Radiographie du thorax de face démontrant la cardiomégalie

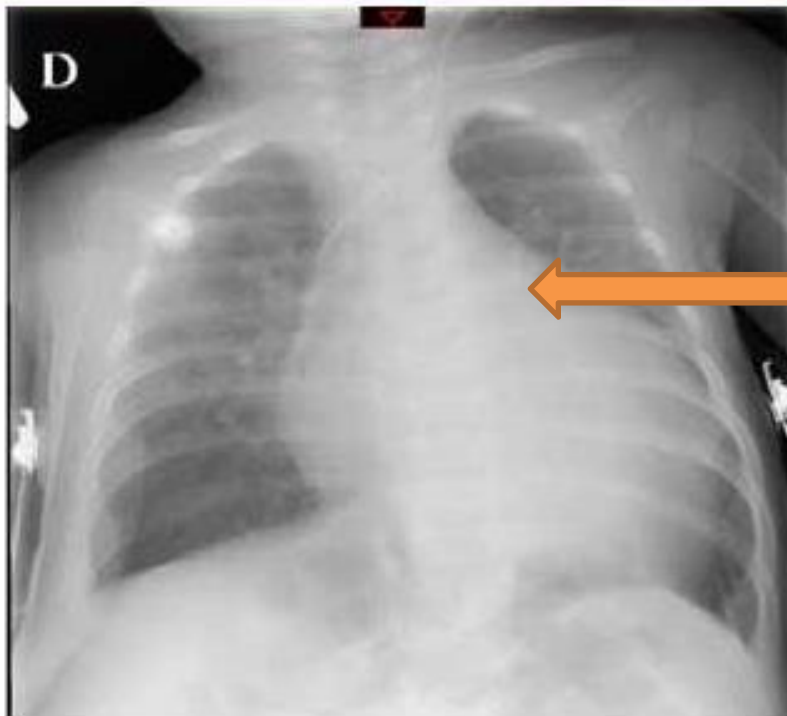

figure 2 : Échographie cardiaque : dilatation marquée du ventricule gauche





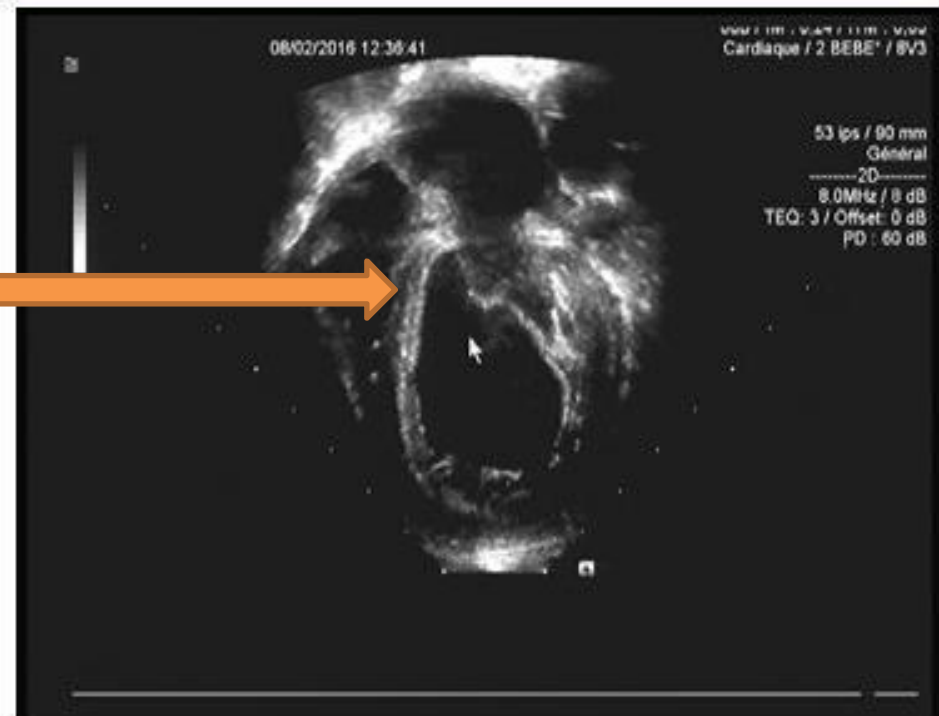

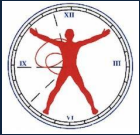

Pierre
ATHIAS

Never Stop Learning

Echographie hypertrophie Cardiaque

figure 1 : Radiographie du thorax de face démontrant la cardiomégalie

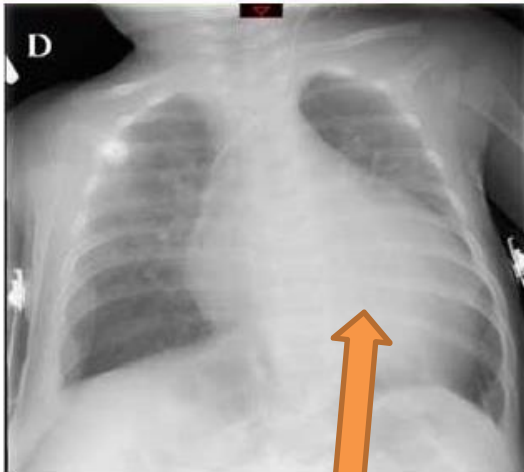

figure 2 : Échographie cardiaque : dilatation marquée du ventricule gauche



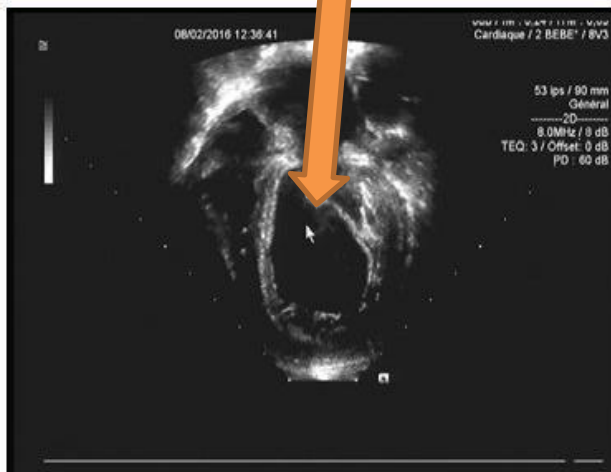

Vélocimétrie Doppler colorisée

figure 3 : Doppler couleur : insuffisance mitrale majeure



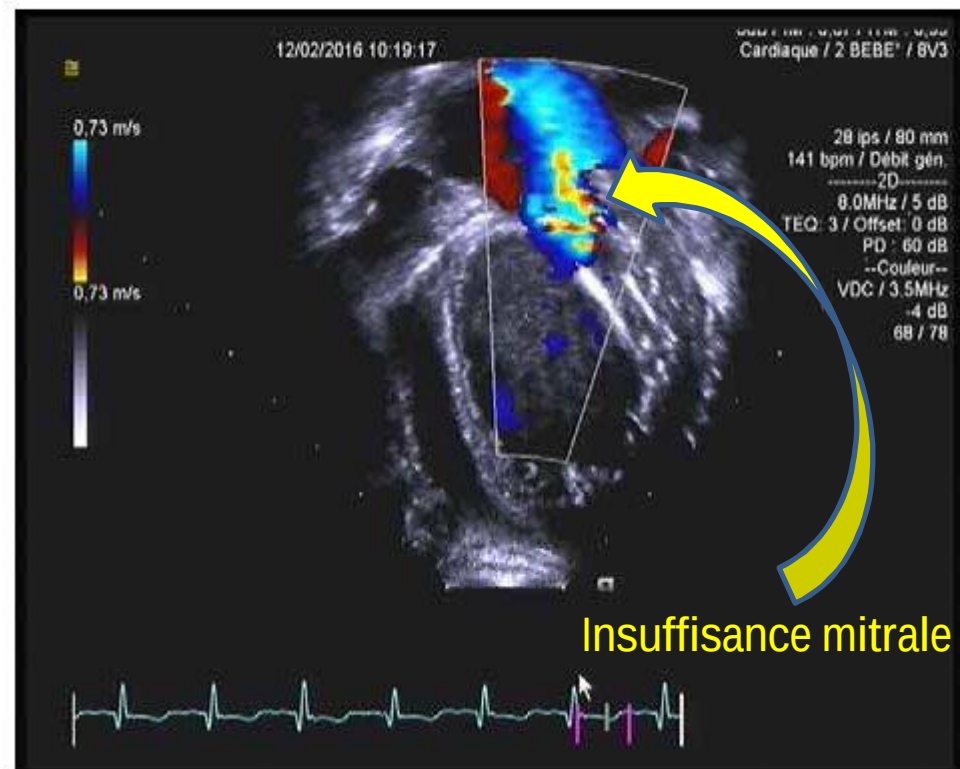

Insuffisance mitrale



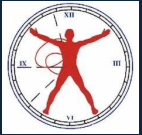

Pierre
ATHIAS

Never Stop Learning

Radiographie Insuffisance Cardiaque



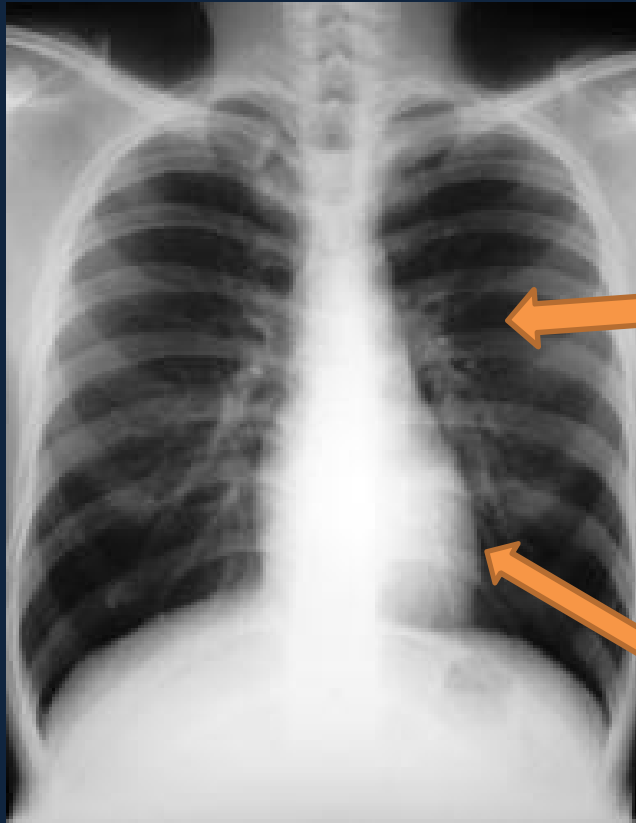

normal



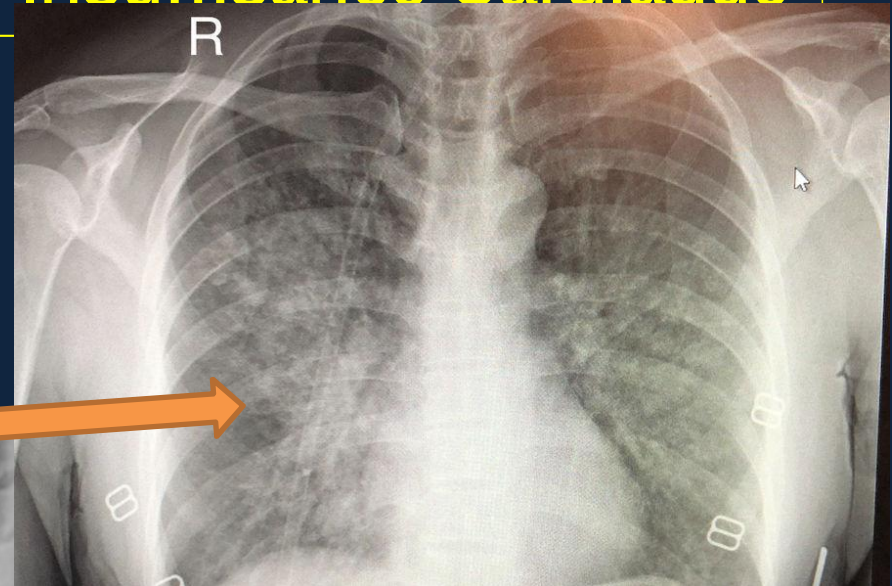

œdème pulmonaire



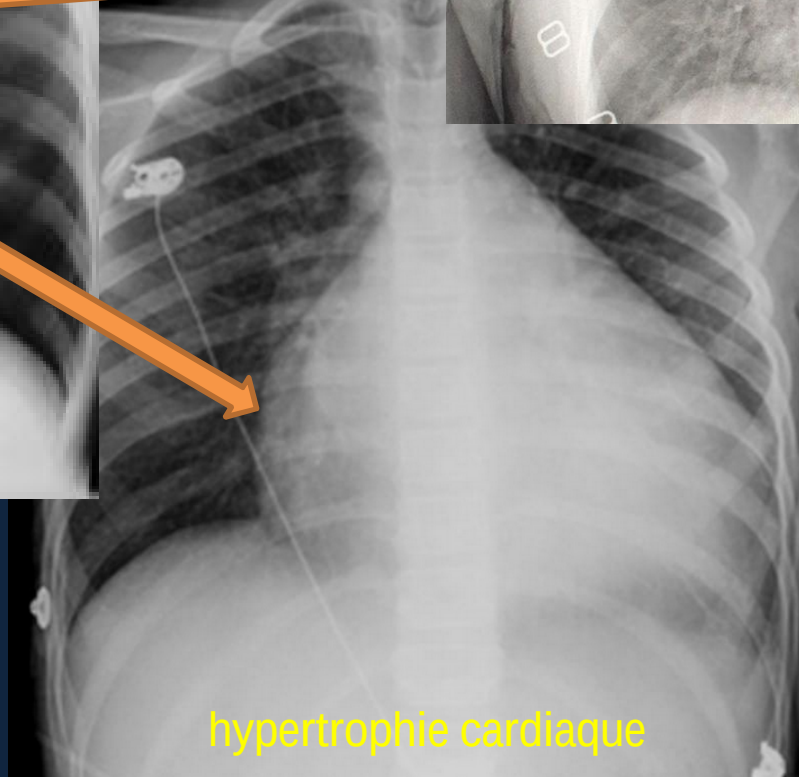

hypertrophie cardiaque



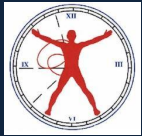

**Pierre
ATHIAS**

Never Stop Learning

IRM hypertrophie Cardiaque



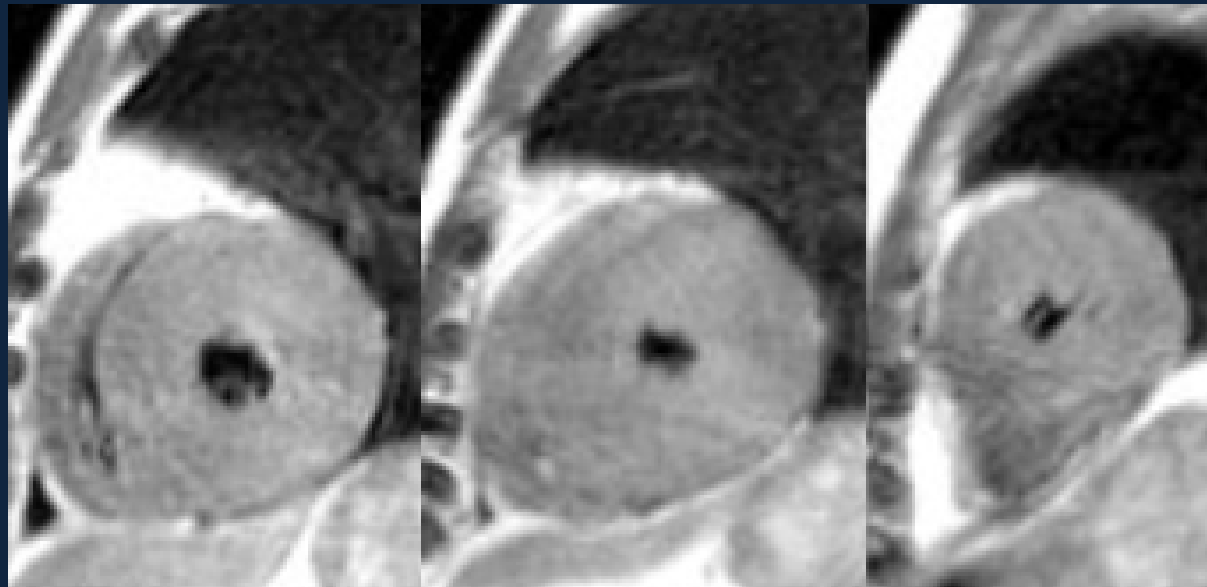

Frac. d'éjection	43.7 %	Volume ED	140.2 ml
Débit	61.3 ml	Volume ES	70.9 ml
Débit cardiaque	5.0 l/min	Rythme card.	82.0 bpm

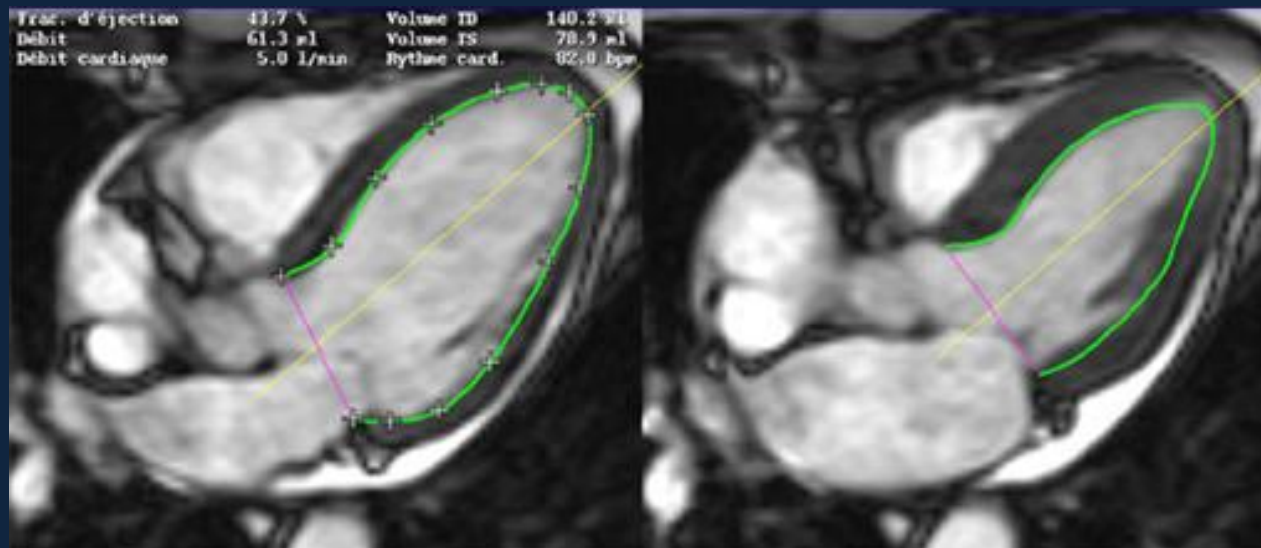

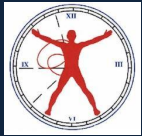

Pierre
ATHIAS

Never Stop Learning

Scintigraphie Cardiaque

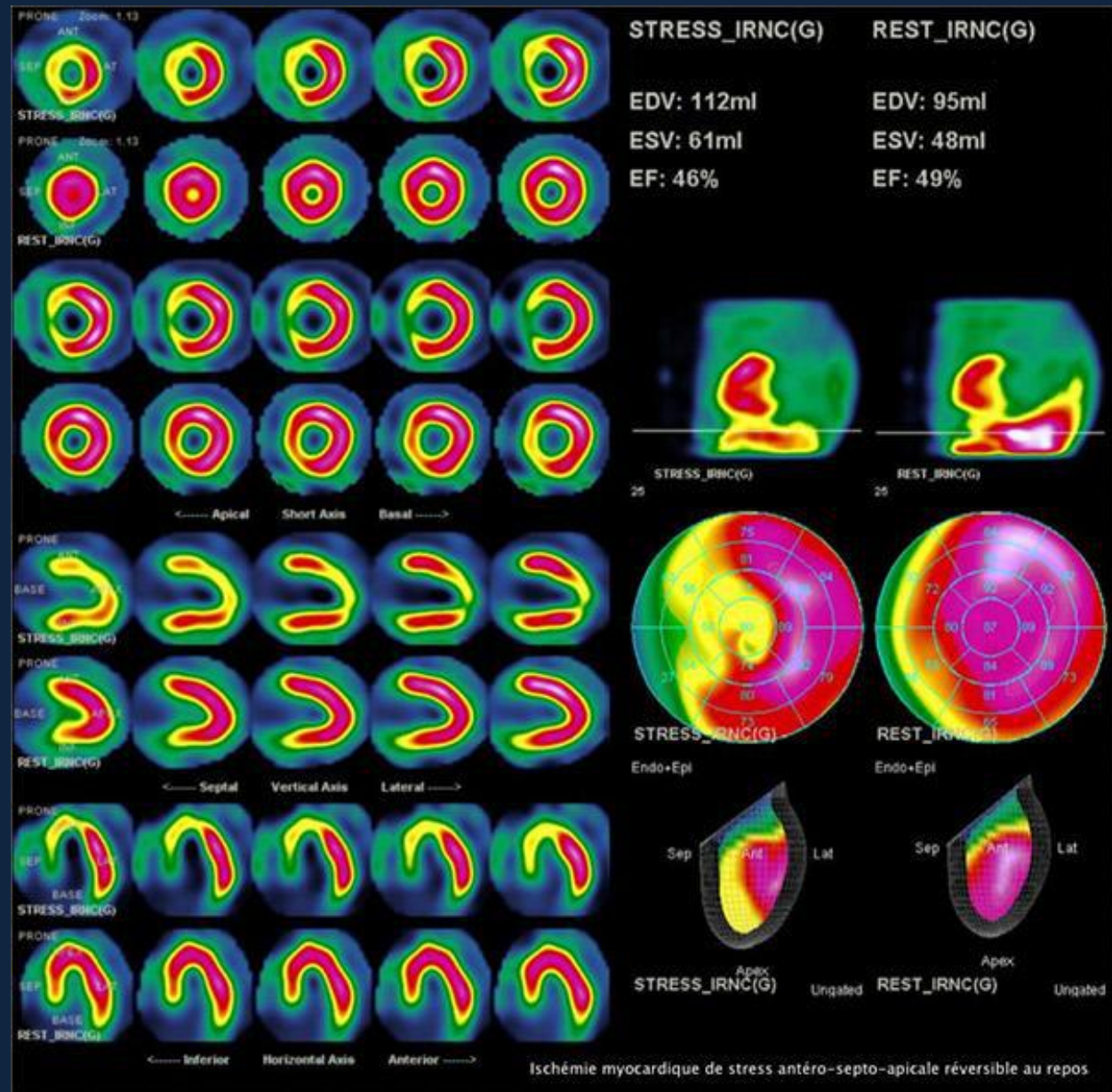

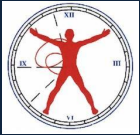

**Pierre
ATHIAS**

Never Stop Learning

Electrocardiogramme de l'insuffisant cardiaque



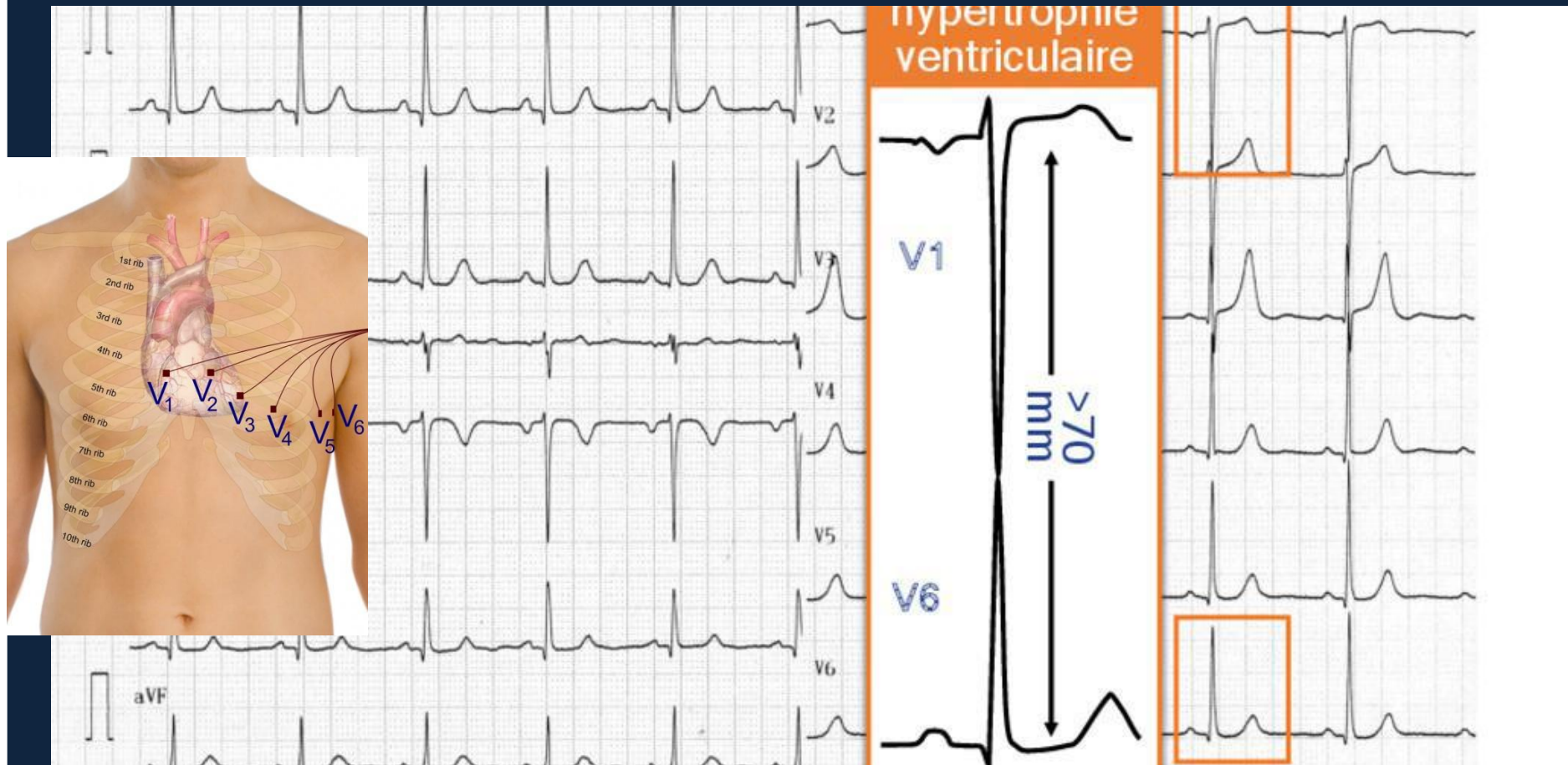

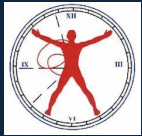

**Pierre
ATHIAS**

Never Stop Learning

CardioMEMS : télésurveillance de l'insuffisant cardiaque

A



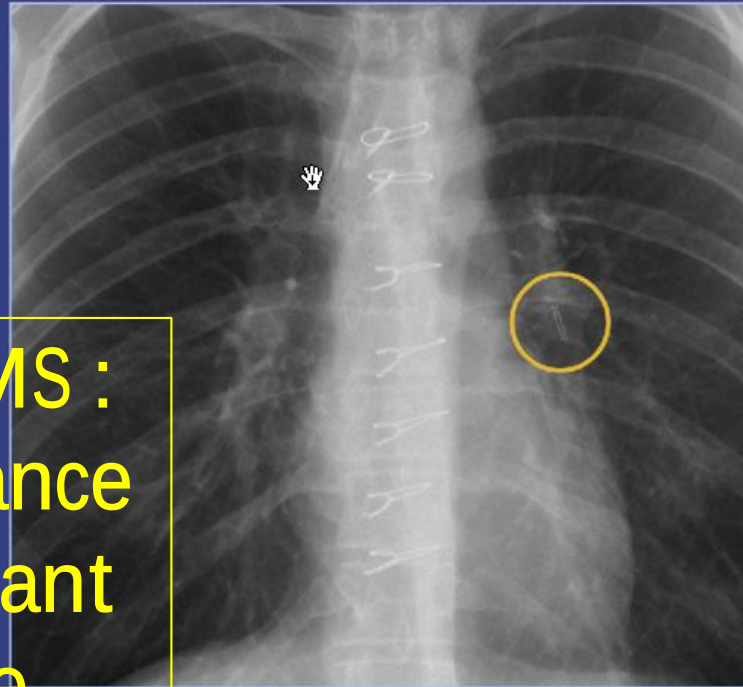

Pulmonary Artery Sensor : X-Ray

B



Pulmonary Artery
Pressure Sensor

C



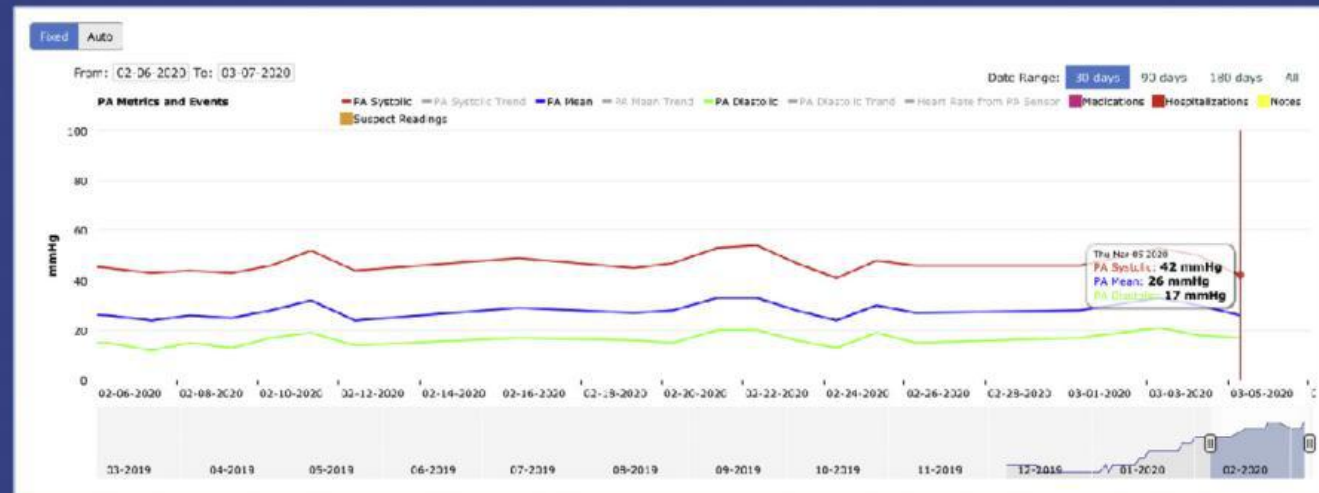

Pulmonary Artery Pressure Report